

The Value of Apparent Diffusion Coefficient in Differentiating Metastatic from Benign Non Metastatic Axillary Lymph Nodes in Women with Breast Cancer

Saja Amer Zaki¹, Mohammed Al-Hilli²

ABSTRACT:

BACKGROUND:

Breast cancer is the most common woman cancer. Accurate diagnosis of metastatic axillary lymph node (ALN) have an important role because it controls the clinical therapeutic schedule and influence overall disease prognosis.

The development of MRI including DWI\ADC sequences improve the detection of axillary lymph nodes metastasis using the Brownian phenomena this represents an important non-invasive method with no need for contrast media.

OBJECTIVE:

To evaluate the role of the apparent diffusion coefficient in the differentiation between metastatic and benign non metastatic axillary lymph nodes.

PATIENTS AND METHODS:

A prospective cohort study was conducted at Oncology teaching hospital in Medical city teaching compass during a period of 10 months between January 2022 until November 2022.

Our study includes 58 women. MRI was performed using a 1.5 Tesla MRI using a dedicated bilateral sixteen channel breast coils. The mean ADC value were measured for axillary lymph nodes and results were compared with histopathological findings.

The optimal ADC cut off values were evaluated using receiver coefficient characteristic (ROC) curves.

RESULTS:

The histopathological examination reveals that 37.9% of examined lymph nodes were metastatic and 62.1% was non-metastatic.

The ADC value of the metastatic ALN was significantly lower than that of the non-metastatic ALN ($0.78 \times 10^{-3} \text{ mm}^2/\text{s}$ vs $2.39 \times 10^{-3} \text{ mm}^2/\text{s}$, $P= 0.009$).

The optimal cut-off ADC value for the discrimination between metastatic and non-metastatic lymph-nodes was $0.97 \times 10^{-3} \text{ mm}^2/\text{s}$ with sensitivity and specificity of 95.5% and 100% respectively, and accuracy of 98.3%. Positive predictive value and negative predictive value of ADC were 100% and 97.3% respectively.

CONCLUSION:

The ADC value obtain important role in prediction of axillary lymph nodes metastasis with a diagnostic accuracy of 98.3% in this study.

KEY WORDS: Breast cancer, axillary lymph nodes, magnetic resonance imaging, apparent diffusion coefficient.

¹M.B.Ch.B-FIBMS(RAD)Ministry Of Health

²M.B.Ch.B - F.I.C.M.S (RAD) Consultant Radiologist/Baghdad Ghazi Alhariry hospital for surgical specialization Chief of Arab board for diagnostic radiology.



INTRODUCTION:

Breast cancer poses a significant threat to women's health and is the most prevalent form of cancer among female patients globally. A thorough examination of axillary lymph node (ALN) infiltration plays a vital role in the care of breast cancer patients, as it serves as a crucial predictive factor and impacts both clinical and treatment approaches. Therefore, it is imperative

to accurately assess axillary lymph node metastases in newly diagnosed cases of breast cancer to determine cancer stage and plan appropriate treatment strategies^(1,2).

Despite advancements, distinguishing between benign and metastatic lymph nodes through non-invasive methods remains challenging and can lead to delays in diagnosing metastatic risk⁽³⁾.

Currently, sentinel node biopsy, often followed by axillary dissection, is a common practice during surgery. However, studies indicate that up to 70% of clinically non-metastatic breast cancer patients have no malignant axillary infiltration during dissection. Moreover, this surgical procedure carries risks of complications such as lymphedema, arm pain, infection, or seroma^(4,5). Preoperative examination techniques like magnetic resonance imaging (MRI), computed tomography, and ultrasonography provide limited qualitative and quantitative information on axillary nodal status, focusing on morphological features and nodal dimensions. However, these features have limitations in accurately distinguishing between metastatic and benign lymph nodes^(6,7). Diffusion-weighted imaging (DWI), a functional imaging modality, offers a promising alternative. DWI eliminates the need for gadolinium-based contrast agents and is commonly used in assessing breast tumors⁽⁸⁾.

Diffusion-weighted imaging (DWI) is a functional imaging technique that does not require the use of intravenous contrast agents containing gadolinium. Its widespread application in assessing breast tumors underscores its utility and effectiveness in clinical practice⁽⁹⁾.

Anatomy

The breast is a symmetrical organ that present in the front of the chest wall on both sides of the midline.

The Axillary Lymph Nodes

Gross Anatomy

There are five distinct groupings of axillary lymph nodes, namely the lateral (humeral), anterior (pectoral), posterior (subscapular), central, and apical nodes. The apical nodes hold a significant position as they serve as the central hub where all axillary lymphatic pathways converge⁽¹⁰⁾.

Lymphatic Pathways

The pectoral group of axillary nodes can be reached by the lymphatic vessels that travel along the side of the pectoralis major muscle. Lymphatic flow can be directed towards the

apical nodes of the axilla by following pathways through or between the pectoralis muscles. As they pass through the pectoralis major muscle, the lymphatic channels often run alongside blood vessels, eventually leading to the parasternal (internal thoracic) lymph nodes⁽¹¹⁾.

Surgical Levels

Axillary lymph nodes are classified into three surgical levels:

- Level I: Located at the lower edge of the pectoralis minor muscle.
- Level II: Situated below and posterior to the pectoralis minor muscle.
- Level III: Found above and medial to the pectoralis minor muscle.⁽¹²⁾

Axillary nodal evaluation in breast cancer

- When diagnosing breast cancer in women, it is important to take note of any lymph nodes that appear round or irregular in shape, show a loss of fatty hila, or exhibit asymmetric cortical thickening. These characteristics should raise suspicion. Therefore, it is crucial to carefully document the quantity and position of these suspicious nodes, as well as any potential extra nodal extension.
- Accurate assessment of axillary nodal metastasis burden is essential for informing multidisciplinary team decision-making processes.⁽²⁾

DWI of lymph node metastases

Recent studies indicate that MRI, including diffusion-weighted imaging (DWI) and apparent diffusion coefficient (ADC) values, can be considered a valuable method for both diagnosing and quantitatively measuring various neoplasms^(13,14); Specifically, numerous studies have demonstrated significantly lower apparent diffusion coefficient (ADC) values in malignancies compared to benign lesions and normal tissues^(15,16).

The proposed functional mechanism suggests that metastatic lymph nodes invaded by tumor cells exhibit high cellularity, resulting in reduced extracellular and intracellular spaces. This restriction in space limits the mobility of water molecules, ultimately leading to a decrease in apparent diffusion coefficient (ADC) values.⁽¹⁷⁾

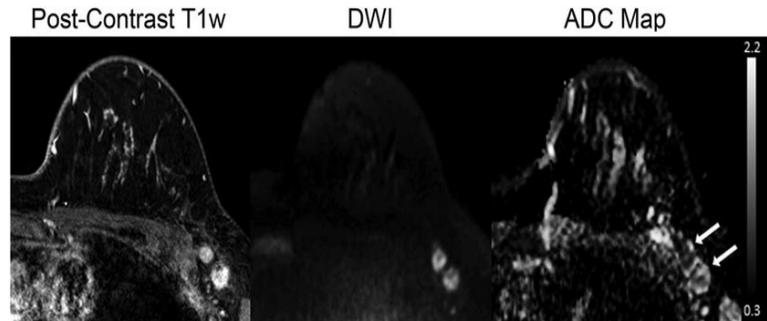

Figure 1: In this case of axillary lymph node metastasis of invasive ductal carcinoma in her left breast. The MRI revealed few abnormal axillary lymph nodes, which were confirmed to be infiltrated by cancer cells upon biopsy. These lymph nodes exhibited enhancement on post-contrast T1-weighted images and hyperintense signal intensity on diffusion-weighted imaging (DWI) with a b-value of 1000 s/mm^2 , indicative of restricted diffusion. Additionally, the apparent diffusion coefficient (ADC) map showed low values, measuring $0.83 \times 10^{-3} \text{ mm}^2/\text{s}$ for the anterior lymph nodes and $1.17 \times 10^{-3} \text{ mm}^2/\text{s}$ for the posterior lymph nodes (indicated by arrows).⁽¹⁸⁾

AIM OF THE STUDY:

The aim of this study is to assess the role of the apparent diffusion coefficient in distinguishing between metastatic and benign non-metastatic axillary lymph nodes in Iraqi women with breast cancer across various age groups.

PATIENTS AND METHODS:

Study Design, Settings, and Data Collection Time

From January 2022 to November 2022, a prospective cohort study was carried out at an Oncology teaching hospital within the Medical City teaching campus, spanning a duration of 10 months.

Study Patients and Sample Size

This study includes 58 women, who were newly diagnosed with breast cancer and were referred for preoperative assessment by breast MRI.

Inclusion criteria:

- Newly diagnosed breast cancer patients with complete clinical data including histopathological results.
- patients who underwent preoperative MR examinations, including the axilla within a period of one to six weeks.

Exclusion criteria:

- Poor image quality or motion artefacts.
- Patients with small lymph nodes (dimension less than 6 mm).
- A history of any intervention before MRI examination (radiotherapy, chemotherapy, endocrine therapy or surgery).
- Patients without final histopathological diagnosis.

Administrative Approvals

Approvals were obtained from the Council of Iraqi Board of Medical Specialization and the Oncology Teaching Hospital in Baghdad Medical City.

Ethical Considerations and Official Approvals

Verbal permission was obtained from all patients before collecting data, and all informations were secured and used for research purposes only.

Equipment and Techniques

The MRI procedure was conducted with a Siemens Magnetom Aera system, specifically designed for breast imaging, operating at 1.5 Tesla. The patient was positioned in a prone position and a bilateral sixteen-channel breast coil was used.

Images Analysis and Interpretation

The breast lesion size was measured and the ipsilateral lymph nodes were evaluated morphologically firstly by T1 and T2 sequences for number, size, shape, loss of fatty hilum and cortical thickness, all lymph nodes more than 6 mm in shortest diameter were included.

ADC measurement:

After MRI examination completed, the DWI (p -value 800 s/mm^2) and ADC sequences are reviewed.

The largest and most suspicious lymph nodes was analysed by DWI and the mean ADC value was measured for lymph node by placing ROI (region of interest) area to involve most of cortex of suspicious lymph node with avoiding of central fatty hilum or central necrosis if present and the size of ROI has been chosen according to

DIFFUSION COEFFICIENT IN AXILLARY LYMPH NODES IN WOMEN WITH BREAST CANCER

the size of the lymph node with a minimum ROI area of 0.5 cm².

Histopathological Correlation

The conclusive histopathological findings were acquired through either fine needle aspiration or tru-cut biopsy, guided by ultrasound, targeting the same suspicious lymph nodes. Additionally, post-surgical results were obtained via sentinel lymph node biopsy or axillary curettage surgery.

Statistical Analyses

Statistical analysis was performed utilizing version 25 of the Statistical Package for Social Sciences (SPSS), presenting the data in terms of mean, standard deviation, and ranges. To evaluate the ability of ADC values to differentiate between metastatic and non-

metastatic axillary lymph nodes, Receiver Operating Characteristic (ROC) analysis was employed. A threshold of $p < 0.05$ was considered to indicate statistical significance.

RESULTS:

Patient's Demographics:

Patients' age ranged from 22 to 67 years with a mean of 45.31 ± 10.35 years (Figure 2).

Histopathological Results

According to the histopathological examination of the breast tumors and axillary lymph nodes, the metastatic ALN were found in 22 cases (37.9%) while the other 36 cases (62.1%) were with non-metastatic ALN (Figure 3).

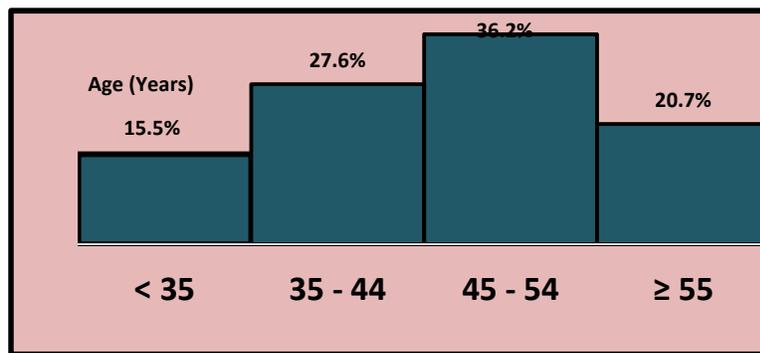

Figure 2: Distribution of the study patients according to age.

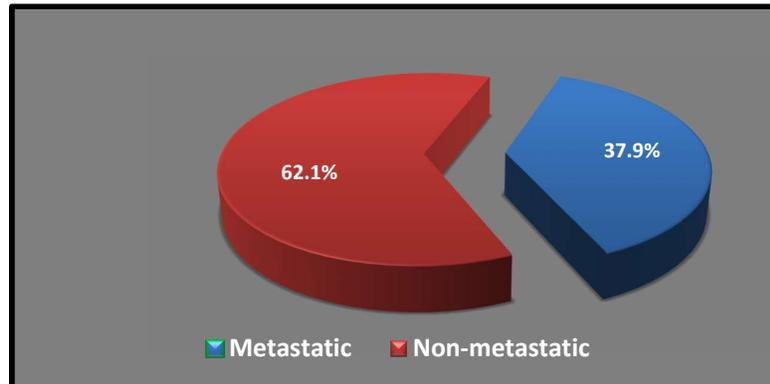

Figure 3: Axillary lymph node status of the biopsied tumors.

MRI characteristics of breast tumor and axillary lymphnodes

The MRI characteristics are summarized at (Table 1).

DIFFUSION COEFFICIENT IN AXILLARY LYMPH NODES IN WOMEN WITH BREAST CANCER

Table 1: Clinical characteristics of the studied breast tumors and axillary lymph nodes.

Clinical Characteristics	No. (n= 58)	Percentage (%)
Tumor Side		
Right	37	63.8
Left	21	36.2
Histological Type		
IDC	47	81.0
Lobular Carcinoma	6	10.3
DCIS	3	5.3
Adenocarcinoma	1	1.7
Sarcoma	1	1.7
Site of Lymph Node		
Ipsilateral	48	82.8
Contralateral	10	17.2
Shape of Lymph Node		
Oval	47	81.0
Round	11	19.0
Loss of Fatty Hilum		
Yes	12	20.7
No	46	79.3

Table 2: Distribution of study patients by axillary lymph nodes status and clinical characteristics of breast tumors.

Tumor Characteristics	Axillary Lymph Node		Total (%) n= 58	P- Value
	Metastatic (%) n= 22	Non-metastatic (%) n= 36		
Tumor Side				
Right	5 (23.8)	16 (76.2)	21 (36.2)	0.095
Left	17 (45.9)	20 (54.1)	37 (63.8)	
Histological Type				
IDC	17 (36.2)	30 (68.3)	47 (81.0)	0.241
Lobular Carcinoma	4 (66.7)	2 (33.3)	6 (10.3)	
Other	1 (20.0)	4 (80.0)	5 (8.7)	
Site of Suspicious Lymph Node				
Ipsilateral	21 (43.8)	27 (56.2)	48 (82.8)	0.045
Contralateral	1 (10.0)	9 (90.0)	10 (17.2)	
Shape of Lymph Node				
Oval	11 (23.4)	36 (76.6)	47 (81.0)	0.001
Non oval	11 (100.0)	0 (0)	11 (19.0)	
Loss of Fatty Hilum				
Yes	12 (100.0)	0 (0)	12 (20.7)	0.001
No	10 (21.7)	36 (78.3)	46 (79.3)	

This study found that means of tumor size and number

of the metastatic ALN were significantly higher than non-metastatic ALN (Table 3).

Table 3: Comparison of certain tumor characteristics between metastatic and non-metastatic axillary lymph nodes.

Tumor Characteristics	Axillary Lymph Node		P – Value
	Metastatic Mean ± SD	Non- metastatic Mean ± SD	
Tumor Size (mm)	34.22 ± 16.05	25.02 ± 11.43	0.013
Number of Lymph Node	5.32 ± 1.88	3.97 ± 1.54	0.004
Short Axis (mm)	13.71 ± 4.59	8.44 ± 2.58	0.001
Long Axis (mm)	19.83 ± 2.82	15.08 ± 4.14	0.007
Cortical Thickness (mm)	3.94 ± 0.81	2.01 ± 1.32	0.032

Diagnostic performance of ADC values

The comparison of ADC value revealed that lower than that of the non-metastatic ALN ($0.78 \times 10^{-3} \text{ mm}^2/\text{s}$ vs $2.39 \times 10^{-3} \text{ mm}^2/\text{s}$, $P= 0.009$) (Table 4).

Table 4: Comparison of ADC value between metastatic and non-metastatic lymph nodes.

Clinical Parameter	Axillary Lymph Node		P – Value
	Metastatic Mean ± SD	Non- metastatic Mean ± SD	
ADC ($10^{-3} \text{ mm}^2/\text{s}$)	0.78 ± 0.13	2.39 ± 0.77	0.009

CUT-OFF ADC VALUES

Receiver operating characteristic (ROC) curve analysis was constructed for ADC value as predictors of metastatic ALN. The optimal cut-off ADC value for the discrimination between metastatic and non-metastatic lymph-nodes was $0.97 \times 10^{-3} \text{ mm}^2/\text{s}$. This cut-off value obtained a sensitivity and specificity of 95.5% and 100% respectively, with accuracy of 98.3%. Positive predictive value and negative predictive value of ADC were 100% and 97.3% respectively (Figure 4) and (Table 5).

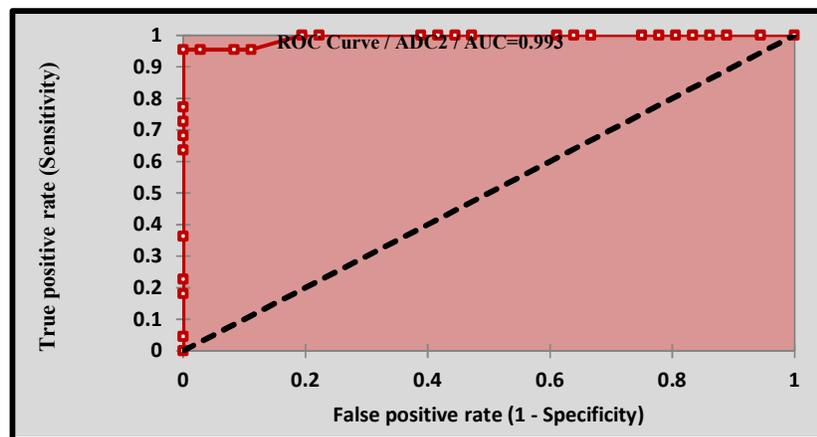

Figure 4: ROC curve of ADC in diagnosis of metastatic ALN in breast tumors.

Table 5: Diagnostic accuracy of ADC in predictions of metastatic ALN.

Clinical Parameters	Cut-off value	SN	SP	PPV	NPV	Accuracy
ADC (10^{-3} mm ² /s)	0.97	95.5%	100%	100%	97.3%	98.3%

Case no.1:

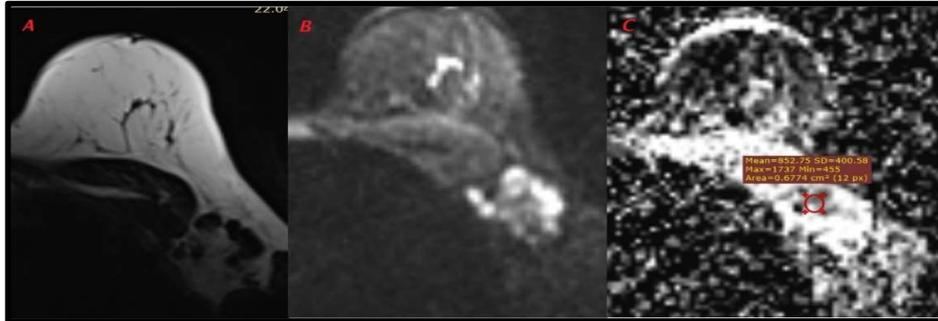

Figure 5: MRI images of a 40 years old female with recent diagnosis of left lobular carcinoma of the breast, A: T2WI, B: DWI 800s/mm² and C: ADC with mean ADC value measurement. The most suspicious lymph node measure 20x21 mm, rounded in shape with loss of fatty hilum, mean ADC value = 0.852×10^{-3} mm²/sec, the histopathological result show metastasis to lymph nodes.

Case no.2:

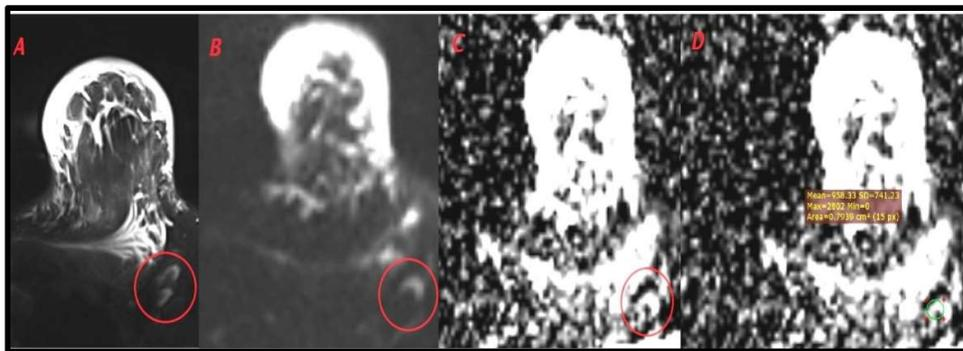

Figure 6: MRI images of a 38 years old female recently diagnosed with invasive ductal carcinoma of the left breast, A : T1WI, B: DWI 800s/mm², C: ADC and D: mean ADC value measurements, the largest one was 18.4x9.2 mm, oval in shape with preserved fatty hilum, cortical thickness was 2.1 mm and mean ADC value = 0.958×10^{-3} mm²/sec, the histopathological results show non metastatic reactionary lymph nodes.

DISCUSSION:

The infiltration of breast cancers from local lesions into the surrounding lymph nodes represents a well-recognized transition from a non-metastatic state to a metastatic state. This progression is a pivotal factor influencing staging, treatment planning, and long-term survival outcomes. Moreover, it significantly impacts the necessary medical and surgical management strategies (19-21).

Recent studies have demonstrated that diffusion-weighted imaging (DWI) coupled with apparent diffusion coefficient (ADC) values serves as a valuable approach for both diagnosing and quantitatively assessing malignant tumors. Furthermore, the utilization of diffusion-weighted imaging alongside Magnetic Resonance Imaging (MRI) has been shown to enhance diagnostic precision in distinguishing

DIFFUSION COEFFICIENT IN AXILLARY LYMPH NODES IN WOMEN WITH BREAST CANCER

between benign and malignant nodes^(77,78); Various studies have consistently shown markedly reduced ADC values in malignant tumors compared to benign lesions and healthy tissues.

In this current study which included 58 female patients with breast cancer, 22 of them with metastatic ALN and 36 with non-metastatic ALN, the mean ADC value of the two groups are compared, the mean

ADC value of malignant lymph nodes is $0.78 \times 10^{-3} \text{ mm}^2/\text{s}$ which is lower than mean ADC value of benign (non-metastatic) lymph nodes which is found as $2.39 \times 10^{-3} \text{ mm}^2/\text{s}$ (P-value < 0.009). The optimal cut-off ADC value for the discrimination between metastatic and non-metastatic lymph-nodes was $0.97 \times 10^{-3} \text{ mm}^2/\text{s}$. Hence, ADC value $< 0.97 \times 10^{-3} \text{ mm}^2/\text{s}$ is a predictor for metastatic ALN with a sensitivity and specificity of 95.5% and 100% respectively.

Table 6: Summary of the studies that evaluate the ADC value of ALN.

Authors	year	Study group	Cut off value	Specificity	Sensitivity
This study	2022	58	$0.97 \times 10^{-3} \text{ mm}^2/\text{s}$	100%	95.5%
Betul et al(22)	2021	102	$0.972 \times 10^{-3} \text{ mm}^2/\text{s}$	86.8%	84.4%
Fereshteh et al(23)	2017	50	$0.904 \times 10^{-3} \text{ mm}^2/\text{s}$	88.9%	87.0%
Mahmoud et al (24)	2016	30	$1 \times 10^{-3} \text{ mm}^2/\text{s}$	91.67%	100%
Dalia et al(25)	2021	77	$0.95 \times 10^{-3} \text{ mm}^2/\text{s}$	63.3%	76.6%
Camilla et al(26)	2020	107	$0.8 \times 10^{-3} \text{ mm}^2/\text{s}$	82.6%	85.96%

Limitations of our study:

1. The axillary regions were not included routinely by the operators in the field of view in the DWI sequence
2. The poor resolution of the DWI sequence for the small axillary lymph nodes (less than 6 mm in shortest dimension).

CONCLUSIONS AND RECOMMENDATION: CONCLUSION:

1. The ADC value has important role in prediction of axillary lymph nodes metastasis with a diagnostic accuracy of 98.3% in our study.
2. The ADC value of the metastatic ALN is significantly lower than that of the non-metastatic ALN ($0.78 \times 10^{-3} \text{ mm}^2/\text{s}$ vs $2.39 \times 10^{-3} \text{ mm}^2/\text{s}$, P= 0.009).
3. The cut of value in discrimination between metastatic and non-metastatic ALN is $0.97 \times 10^{-3} \text{ mm}^2/\text{s}$.

Recommendation:

MRI study with included DWI and ADC is recommended in preoperative assessment of ALN in newly diagnosed breast cancer patients to minimize unnecessary axillary dissection and its complications.

REFERENCES:

1. Luo N, Su D, Jin G, Liu L, Zhu X, Xie D, et al. Apparent diffusion coefficient ratio between axillary lymph node with primary tumor to detect nodal metastasis in breast cancer patients. *Journal of Magnetic Resonance Imaging*. 2013;38(4):824-28.
2. Chang JM, Leung JW, Moy L, Ha SM, Moon WK. Axillary nodal evaluation in breast

cancer: state of the art. *Radiology*. 2020;295(3):500-15.

3. Mansel RE, Fallowfield L, Kissin M, Goyal A, Newcombe RG, Dixon JM, et al. Randomized multicenter trial of sentinel node biopsy versus standard axillary treatment in operable breast cancer: the ALMANAC Trial. *Journal of the National Cancer Institute*. 2006;98(9):599-609.
4. Blanchard DK, Donohue JH, Reynolds C, Grant CS. Relapse and morbidity in patients undergoing sentinel lymph node biopsy alone or with axillary dissection for breast cancer. *Archives of Surgery*. 2003;138(5):482-88.
5. Gillespie TC, Sayegh HE, Brunelle CL, Daniell KM, Taghian AG. Breast cancer-related lymphedema: risk factors, precautionary measures, and treatments. *Gland surgery*. 2018;7(4):379.
6. Ahn HS, Jang M, Kim SM, La Yun B, Lee SH. Usefulness of preoperative breast magnetic resonance imaging with a dedicated axillary sequence for the detection of axillary lymph node metastasis in patients with early ductal breast cancer. *La radiologia medica*. 2019;124(12):1220-8.
7. Liu G, Zhang M-K, He Y, Li X-R, Wang Z-L. Shear wave elasticity of breast lesions: would it be correlated with the extracellular matrix components? *Gland Surgery*. 2019;8(4):399.
8. Liu G, Zhang M-K, He Y, Liu Y, Li X-R, Wang Z-L. BI-RADS 4 breast lesions: could multi-mode ultrasound be helpful for their diagnosis? *Gland surgery*. 2019;8(3):258.

9. Surov A, Meyer HJ, Wienke A. Can apparent diffusion coefficient (ADC) distinguish breast cancer from benign breast findings? A meta-analysis based on 13 847 lesions. *BMC cancer*. 2019;19(1):1-14.
10. Uren RF. Lymphatic drainage of the skin and breast. Locating the sentinel nodes. 1999.
11. Suami H, Pan WR, Taylor GI. Historical review of breast lymphatic studies. *Clinical Anatomy: The Official Journal of the American Association of Clinical Anatomists and the British Association of Clinical Anatomists*. 2009;22(5):531-36.
12. De Paredes ES. *Atlas of mammography*: Lippincott Williams & Wilkins; 2007.
13. Park SH, Moon WK, Cho N, Song IC, Chang JM, Park I-A, et al. Diffusion-weighted MR imaging: pretreatment prediction of response to neoadjuvant chemotherapy in patients with breast cancer. *Radiology*. 2010;257(1):56-63.
14. Sun J-H, Jiang L, Guo F, Zhang X-S. Diagnostic significance of apparent diffusion coefficient values with diffusion weighted MRI in breast cancer: a meta-analysis. *Asian Pacific Journal of Cancer Prevention*. 2014;15(19):8271-77.
15. Jeh SK, Kim SH, Kim HS, Kang BJ, Jeong SH, Yim HW, et al. Correlation of the apparent diffusion coefficient value and dynamic magnetic resonance imaging findings with prognostic factors in invasive ductal carcinoma. *Journal of Magnetic Resonance Imaging*. 2011;33(1):102-9.
16. Woodhams R, Ramadan S, Stanwell P, Sakamoto S, Hata H, Ozaki M, et al. Diffusion-weighted imaging of the breast: principles and clinical applications. *Radiographics*. 2011;31(4):1059-84.
17. Fornasa F, Pinali L, Gasparini A, Toniolli E, Montemezzi S. Diffusion-weighted magnetic resonance imaging in focal breast lesions: analysis of 78 cases with pathological correlation. *La radiologia medica*. 2011;116(2):264-75.
18. Partridge S, Nissan N, Rahbar H, Kitsch A. Sigmund,“. Diffusion-weighted breast MRI: clinical applications and emerging techniques”, *Journal of Magnetic Resonance Imaging*. 2017;45(2):337-55.
19. Gimbergues P, Abrial C, Durando X, Bouedec GL, Cachin F, Penault-Llorca F, et al. Sentinel lymph node biopsy after neoadjuvant chemotherapy is accurate in breast cancer patients with a clinically negative axillary nodal status at presentation. *Annals of surgical oncology*. 2008;15(5):1316-21.
20. Strnad P, Rob L, Krizová H, Zuntová A, Chod J, Halaska M. Sentinel lymphatic node biopsy for breast cancer in practice. *Česká Gynekologie*. 2005;70(4):291-95.
21. Beenken SW, Urist MM, Zhang Y, Desmond R, Krontiras H, Medina H, et al. Axillary lymph node status, but not tumor size, predicts locoregional recurrence and overall survival after mastectomy for breast cancer. *Annals of surgery*. 2003;237(5):732.
22. Duran B, Ucpinar BA. Diagnostic Value of Diffusion Magnetic Resonance Imaging in Detecting Malignant Axillary Lymph Nodes in Breast Cancer Patients. *Medical Bulletin of Haseki/Haseki Tip Bulteni*. 2021;59(5).
23. Hasanzadeh F, Faeghi F, Valizadeh A, Bayani L. Diagnostic value of diffusion weighted magnetic resonance imaging in evaluation of metastatic axillary lymph nodes in a sample of iranian women with breast cancer. *Asian Pacific journal of cancer prevention: APJCP*. 2017;18(5):1265.
24. Latif MA, Shady M, Hegazy MAE, Abdo YM. B-mode ultrasound, sono-elastography and diffusion-weighted MRI in differentiation of enlarged axillary lymph nodes in patients with malignant breast disease. *The Egyptian Journal of Radiology and Nuclear Medicine*. 2016;47(3):1137-49.
25. Elmesidy DS, Badawy EAMO, Kamal RM, Khallaf ESE, AbdelRahman RW. The additive role of diffusion-weighted magnetic resonance imaging to axillary nodal status evaluation in cases of newly diagnosed breast cancer. *Egyptian Journal of Radiology and Nuclear Medicine*. 2021;52(1):1-12.
26. De Cataldo C, Bruno F, Palumbo P, Di Sibio A, Arrigoni F, Clemente A, et al. Apparent diffusion coefficient magnetic resonance imaging (ADC-MRI) in the axillary breast cancer lymph node metastasis detection: A narrative review. *Gland Surgery*. 2020;9(6):2225.